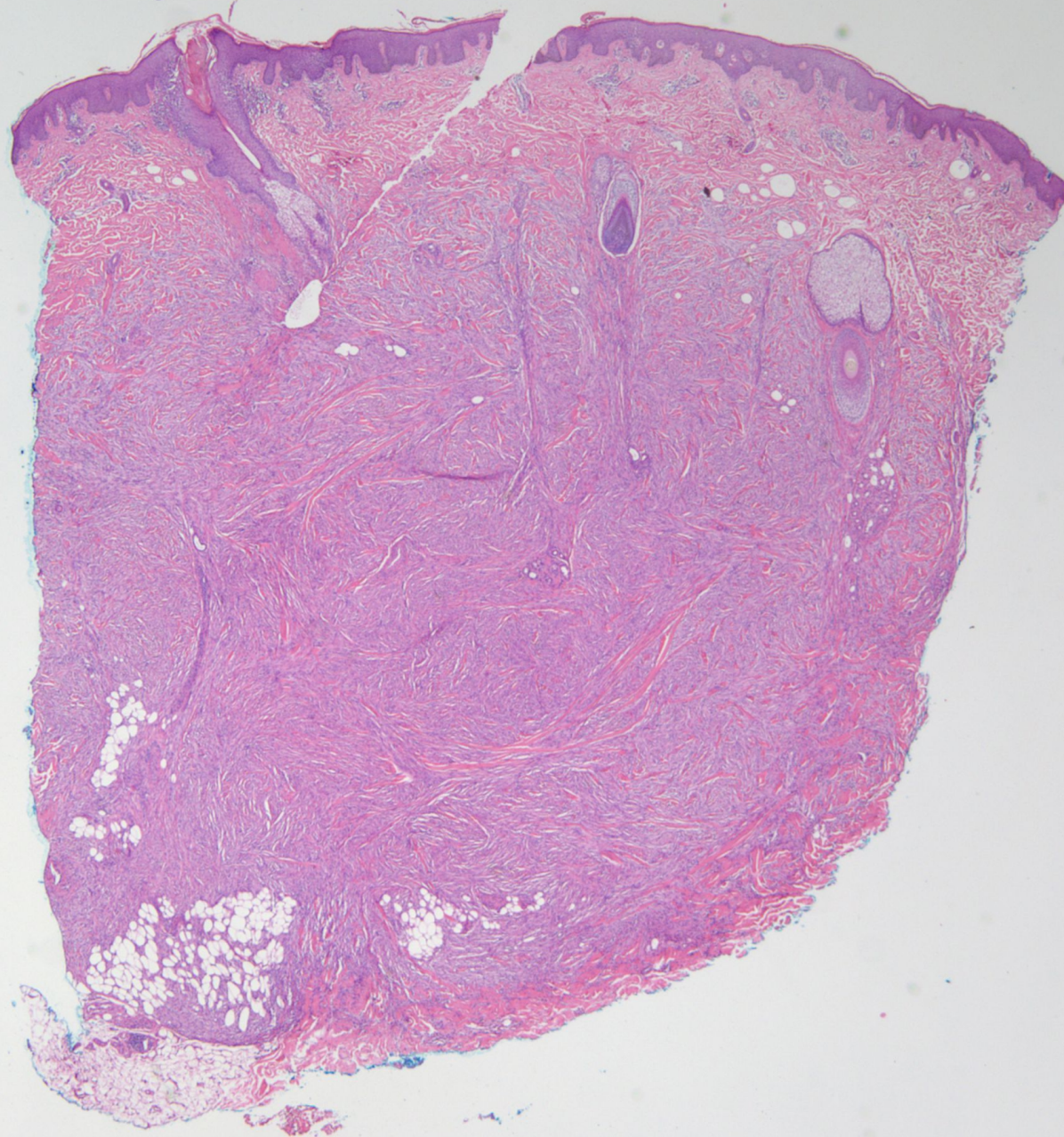
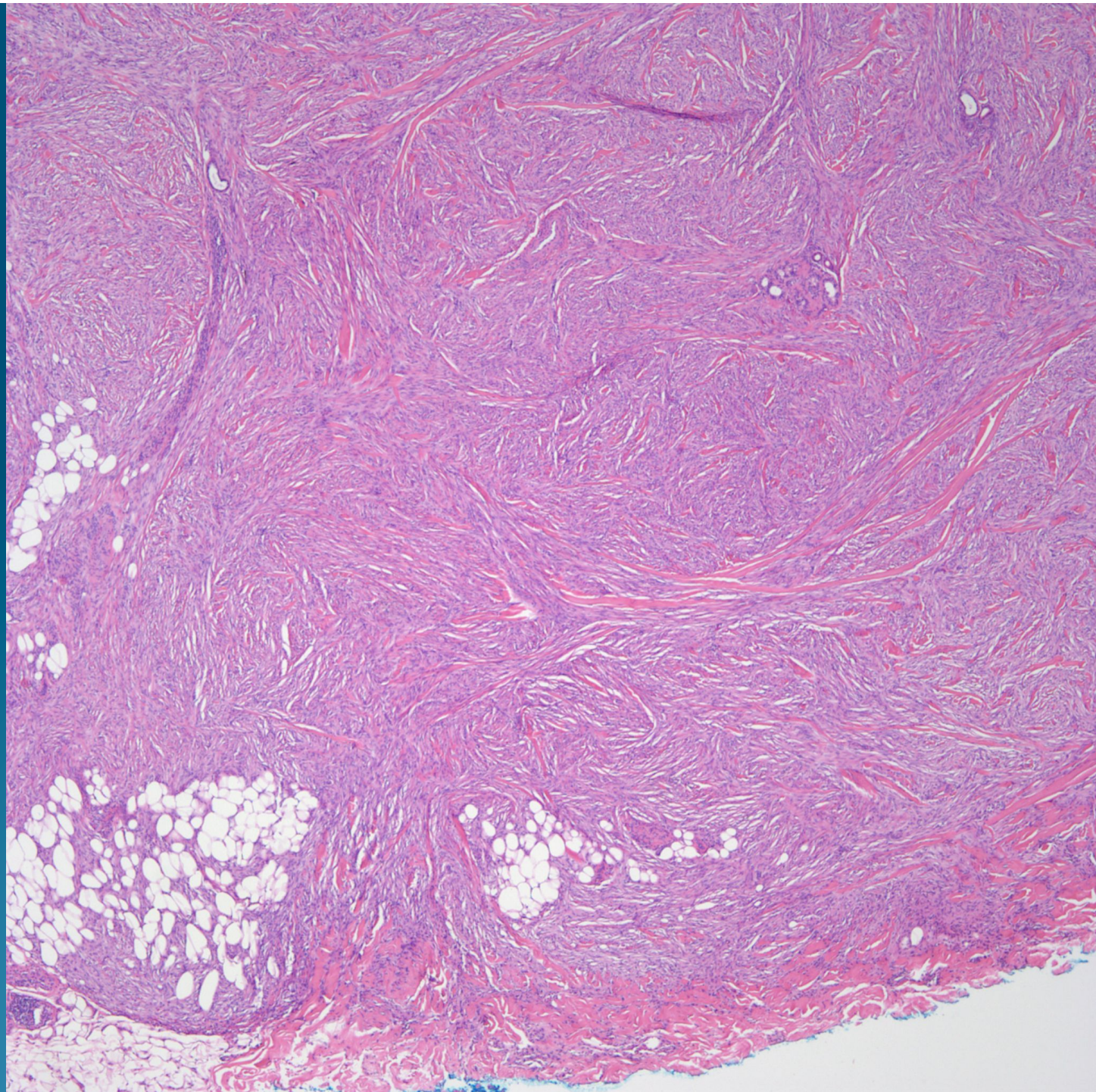
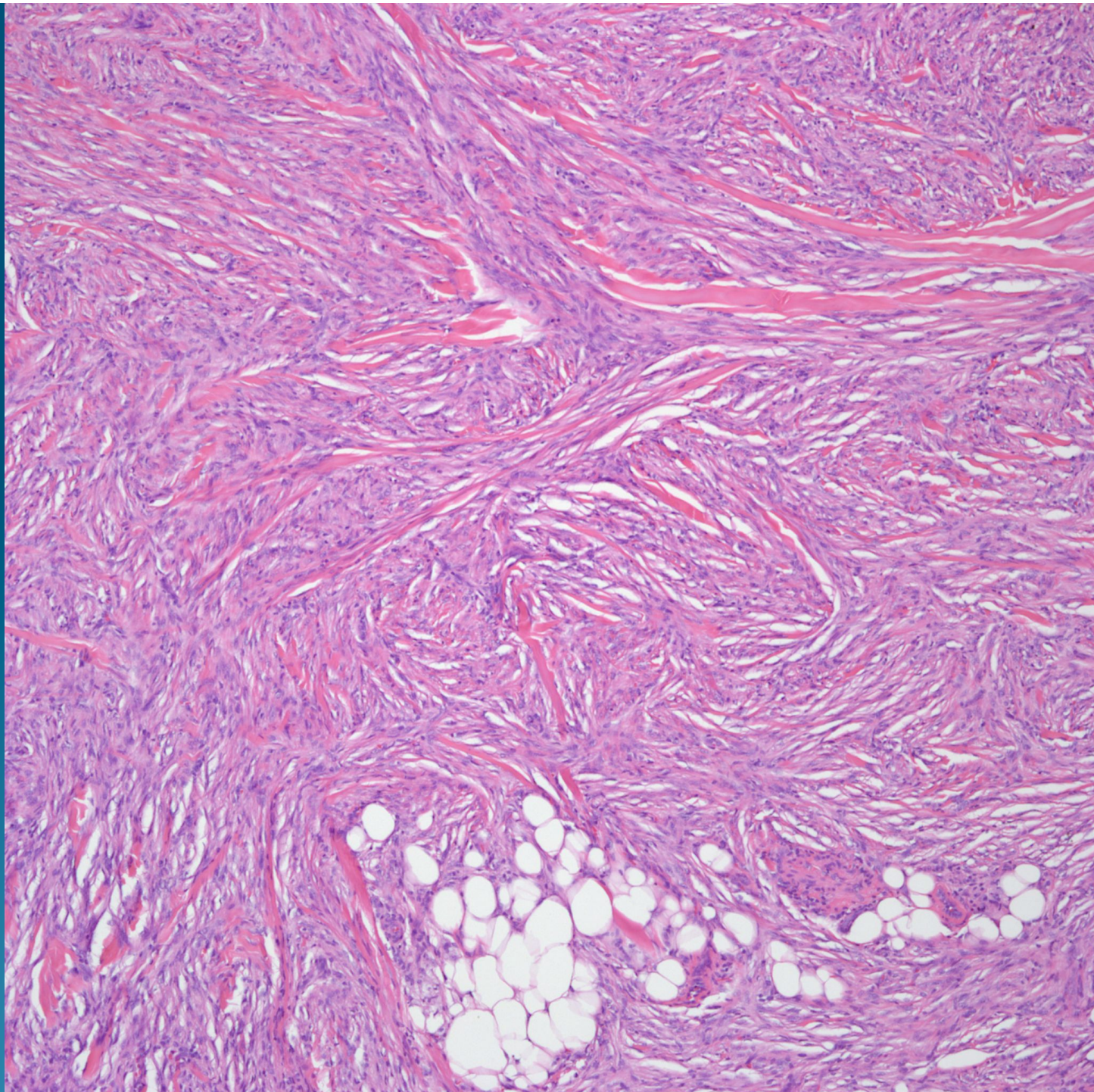
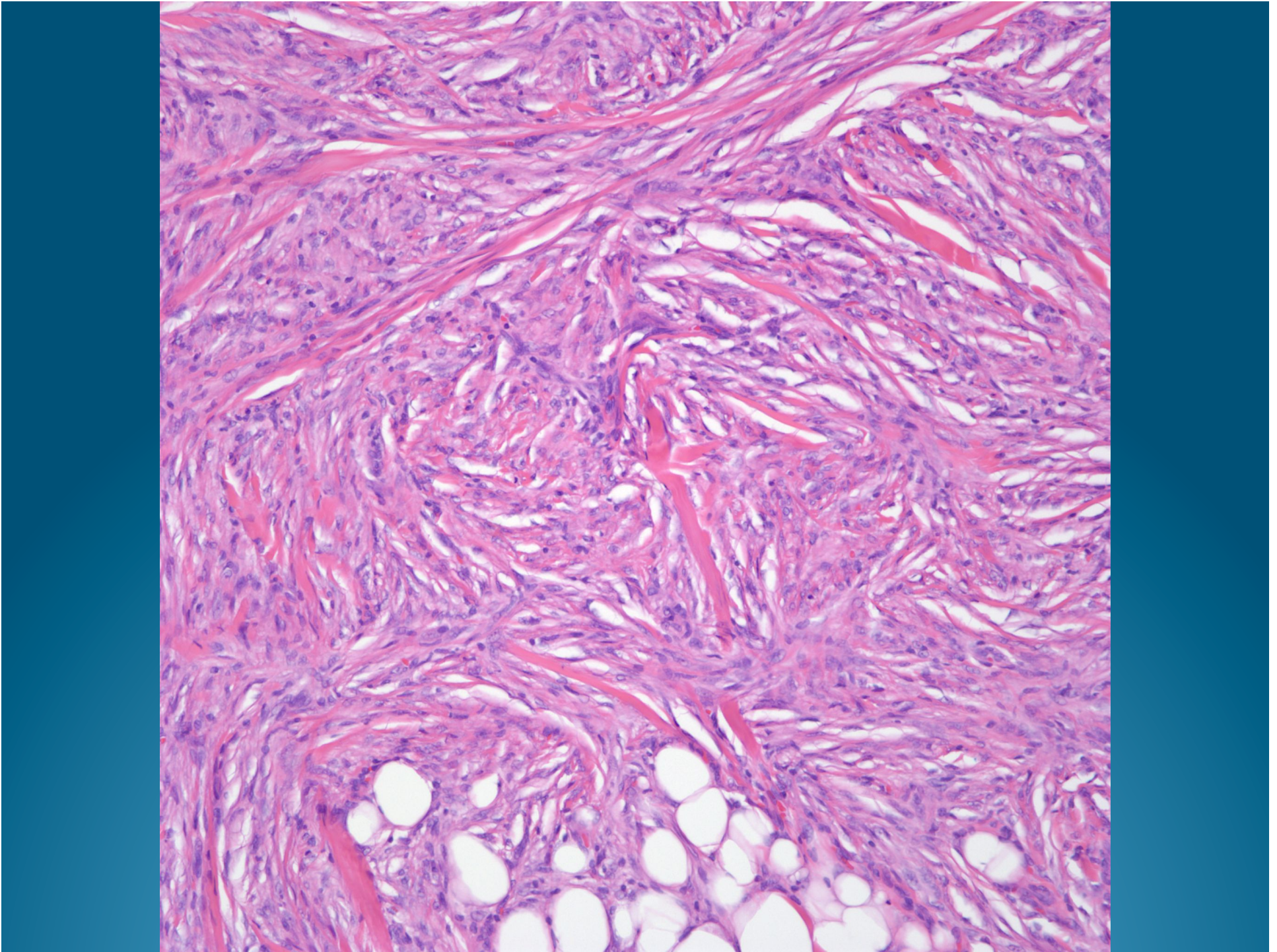
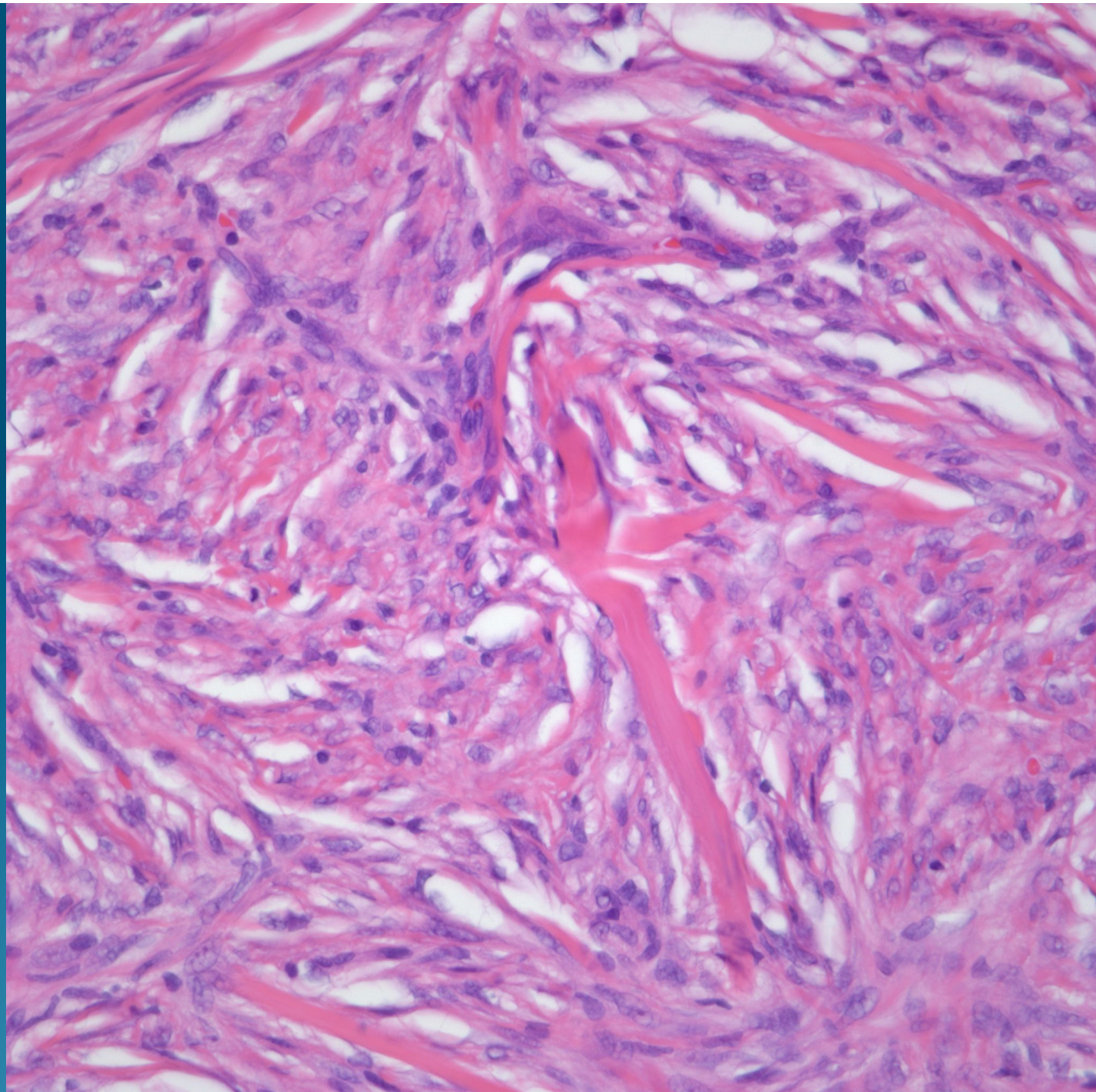










Cellular Dermatofibroma

CD34 negative

Factor XIIIa positive

Mild epidermal hyperplasia



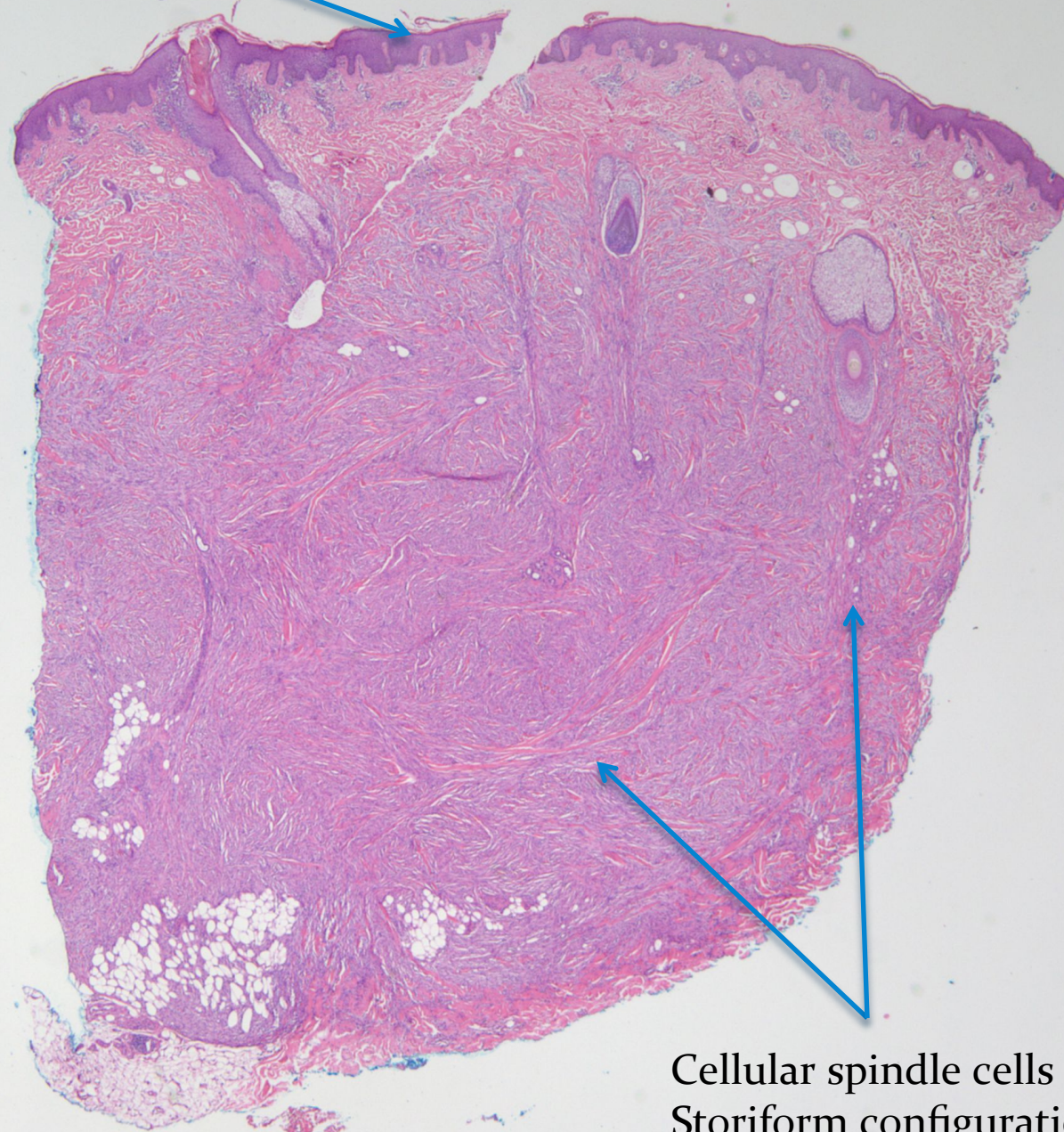

Cellular spindle cells in
Storiform configuration